Left Hand

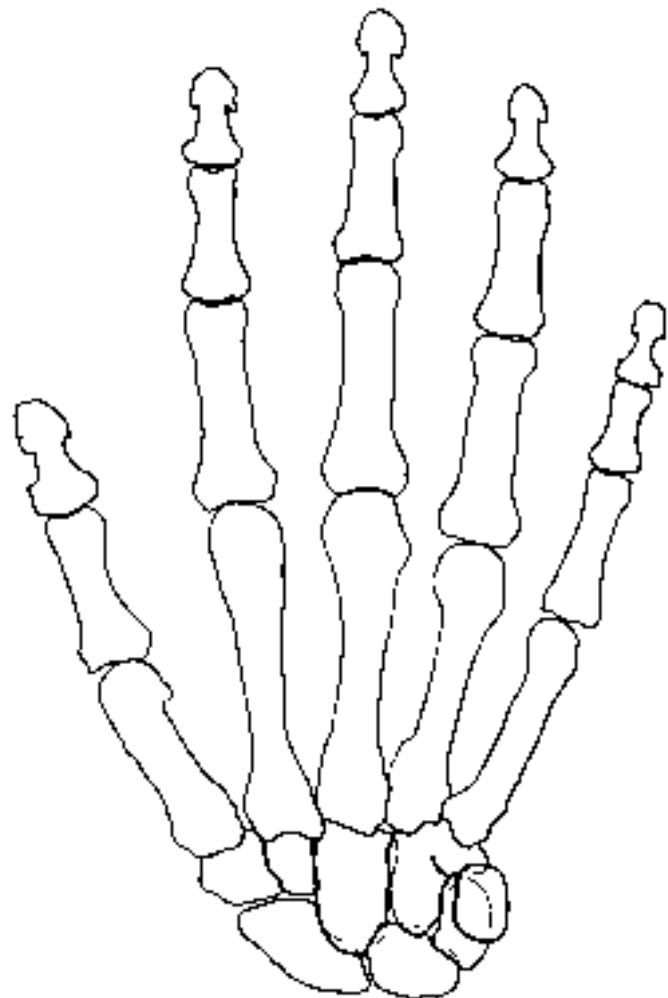

Right Hand



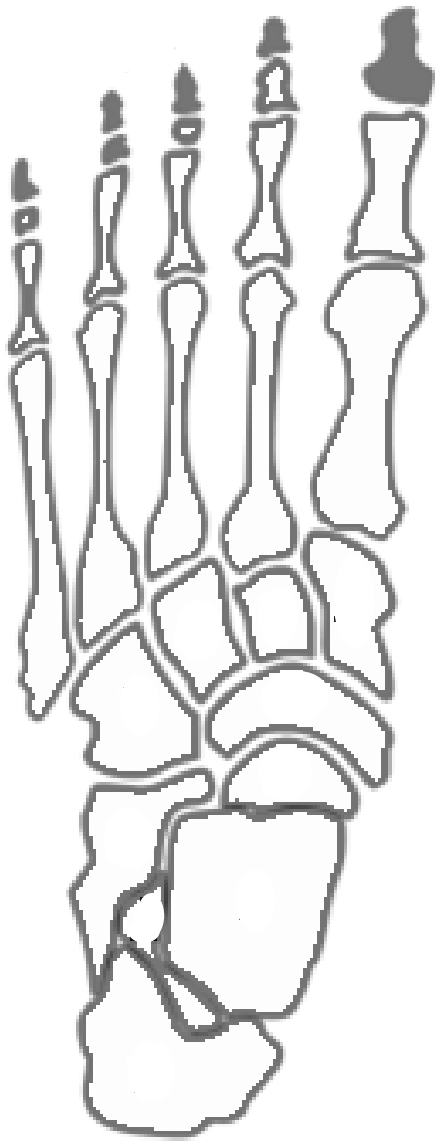

Right Foot

Left Foot





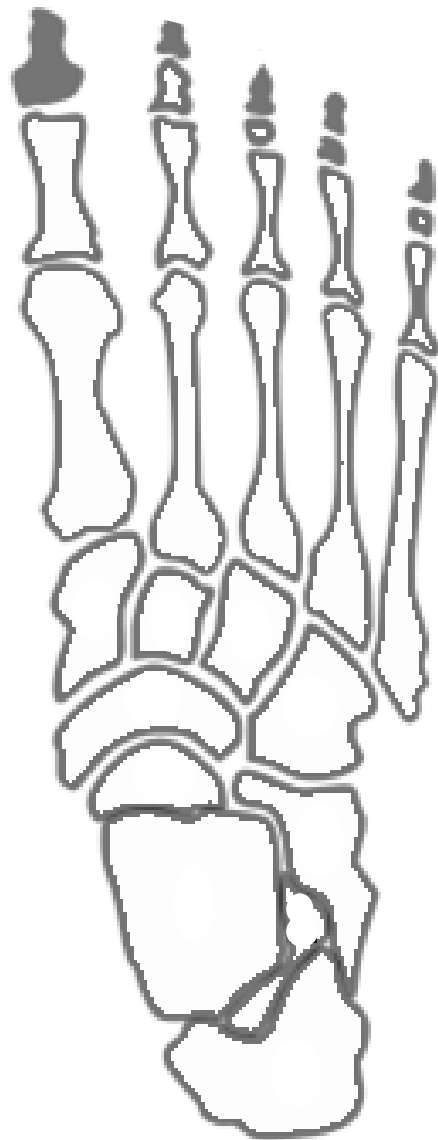

Skull

Clavicle

Sternum



Right Rib



Left Rib



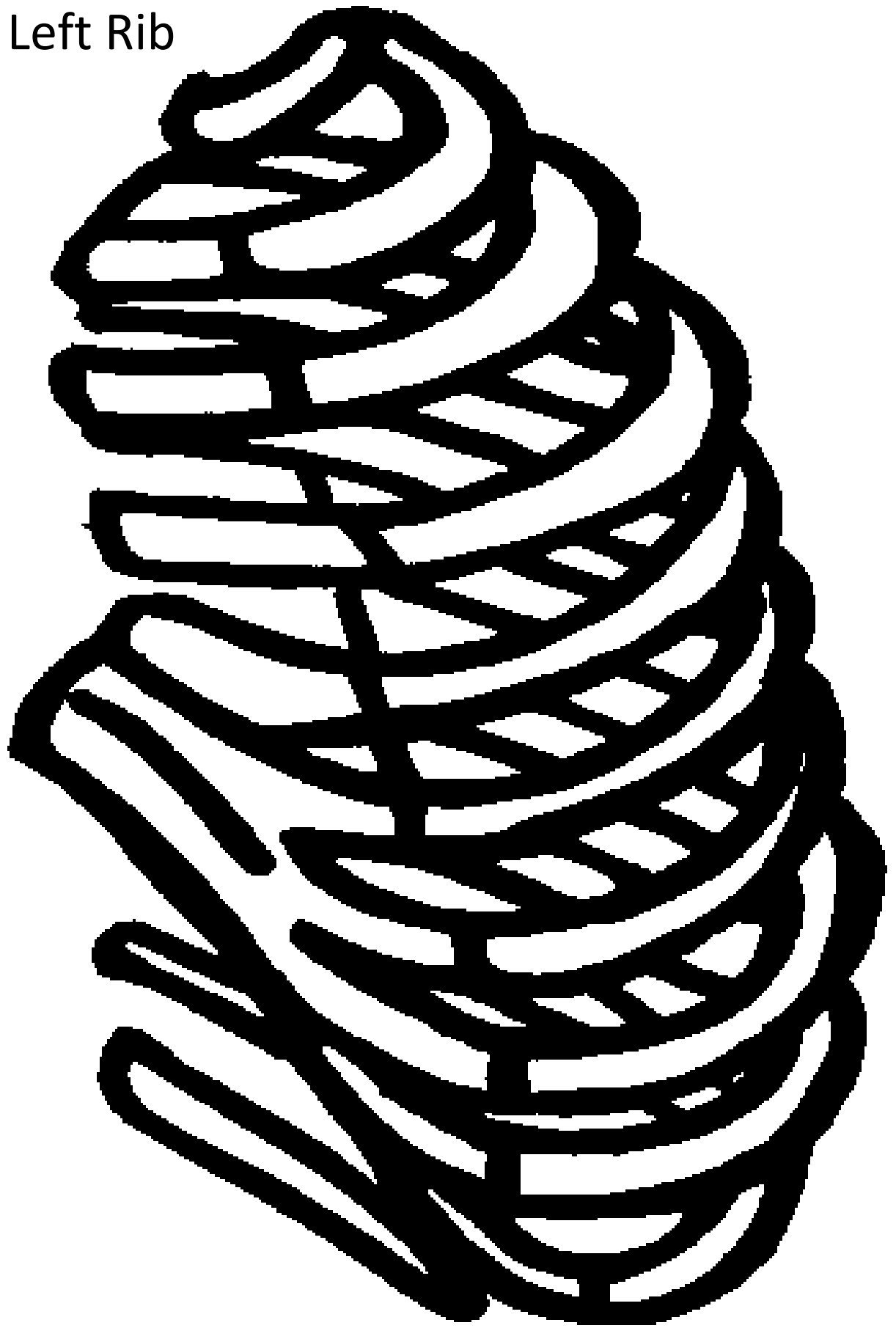

Spinal Column



Ilium



Right Humerus



Left Humerus



Right Ulna



Right Radius

Left Ulna

Left Radius



Right Femur
and
Patella



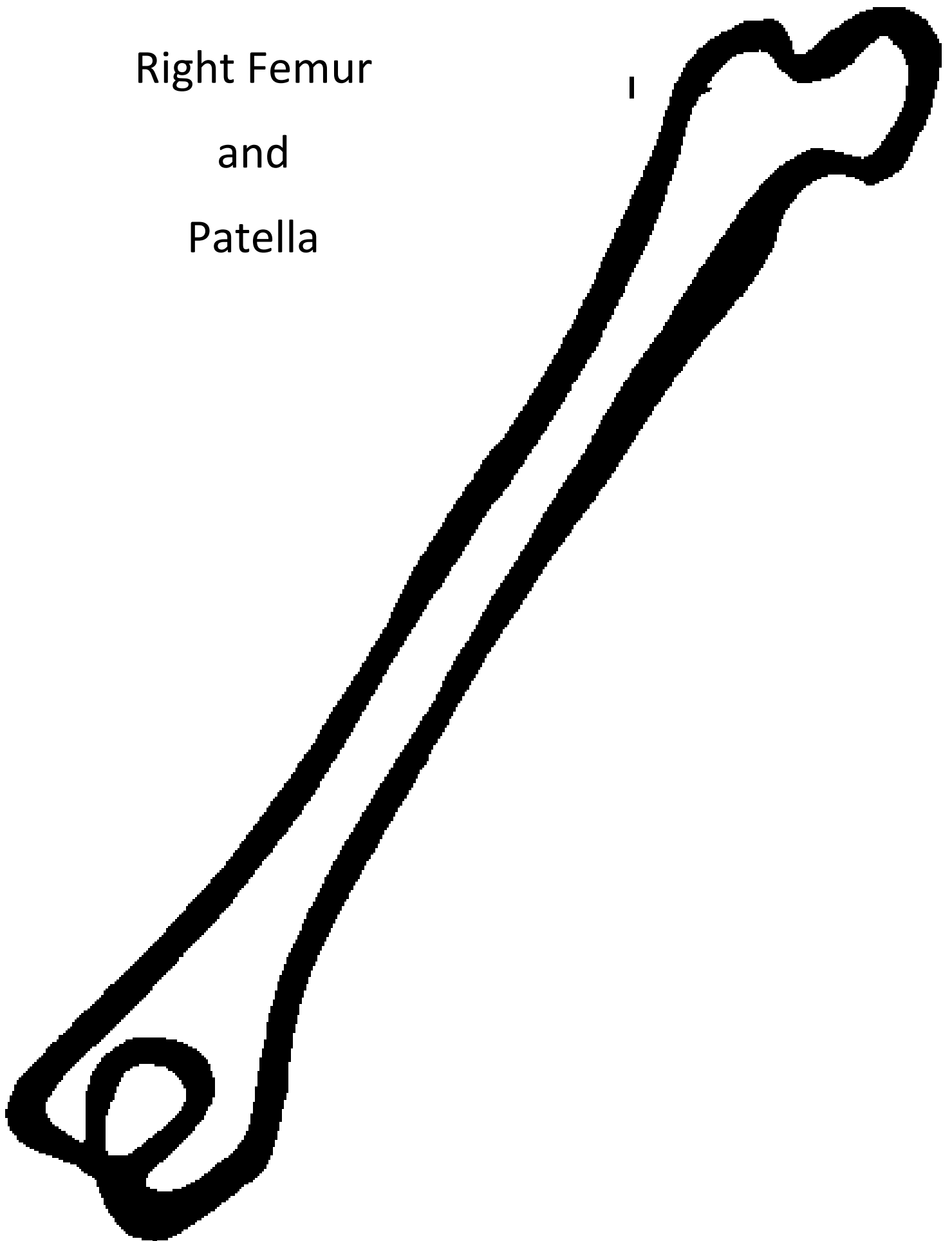

Left Femur
and
Patella



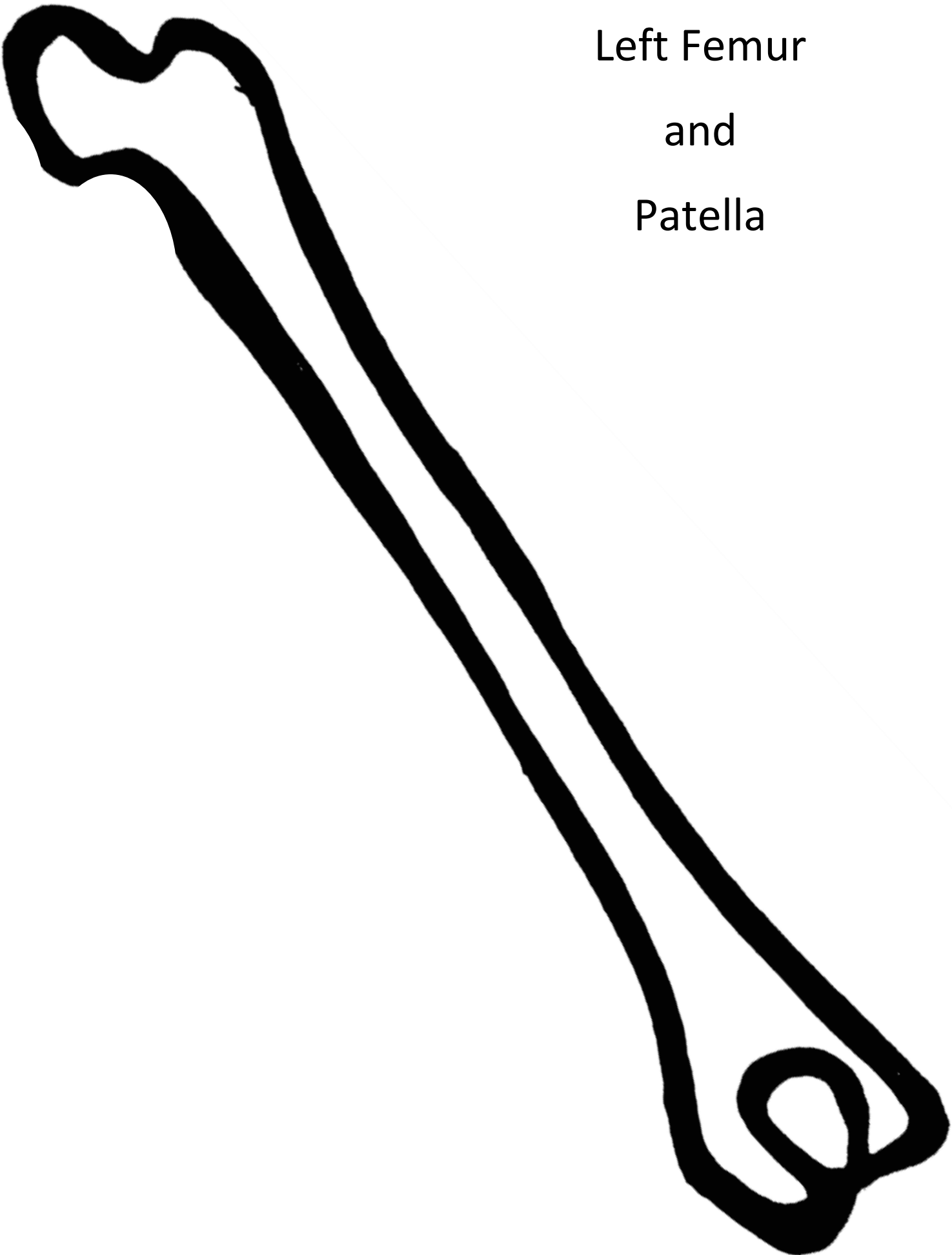

Right Fibula



Right Tibia



Left Fibula

Left Tibia

